



Latin Comparative Pathology Group

The Latin Subdivision of the CL Davis Foundation

Diagnostic Exercise

Case #: 53 Month: February Year: 2015

Contributor: Karina C. Fresneda, DVM. Pathology resident, California Animal Health and Food Safety Laboratory, UC Davis, San Bernardino, California, USA.

Clinical History: Adult hen with a history of sudden death.

Gross and/or microscopic image:



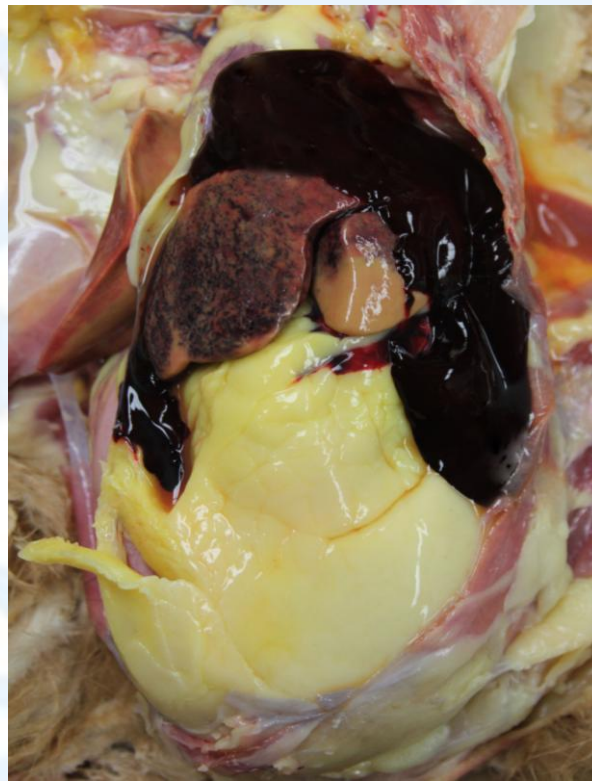

Follow-up questions: Gross description, morphologic diagnosis, and differential diagnosis(es).

Please send your comments/questions to the whole LCPG list by hitting "reply to all". A final document containing this material with answers and a brief discussion will be posted on the C. L. Davis website by the end of the current month (http://www.cldavis.org/lcpg_english.html).