

# Latin Comparative Pathology Group

## The Latin Subdivision of the CL Davis Foundation

### Diagnostic Exercise

Case #: 31 Month: April Year: 2013

**Contributor:** Enrique Paredes-Herbach, DVM Dr. med.vet. – Instituto de Patología Animal, Facultad de Ciencias Veterinarias, Universidad Austral de Chile, Valdivia, Chile.

**Clinical History:** Several steers (approximately 2 years old) had proliferative and ulcerative lesions on the skin (see picture below), mostly on the head, neck and flank regions. Skin biopsies were requested.

**Follow-up questions, please provide:** (a) gross morphologic diagnosis, (b) 3 possible etiologies, and (c) likely histopathological findings.



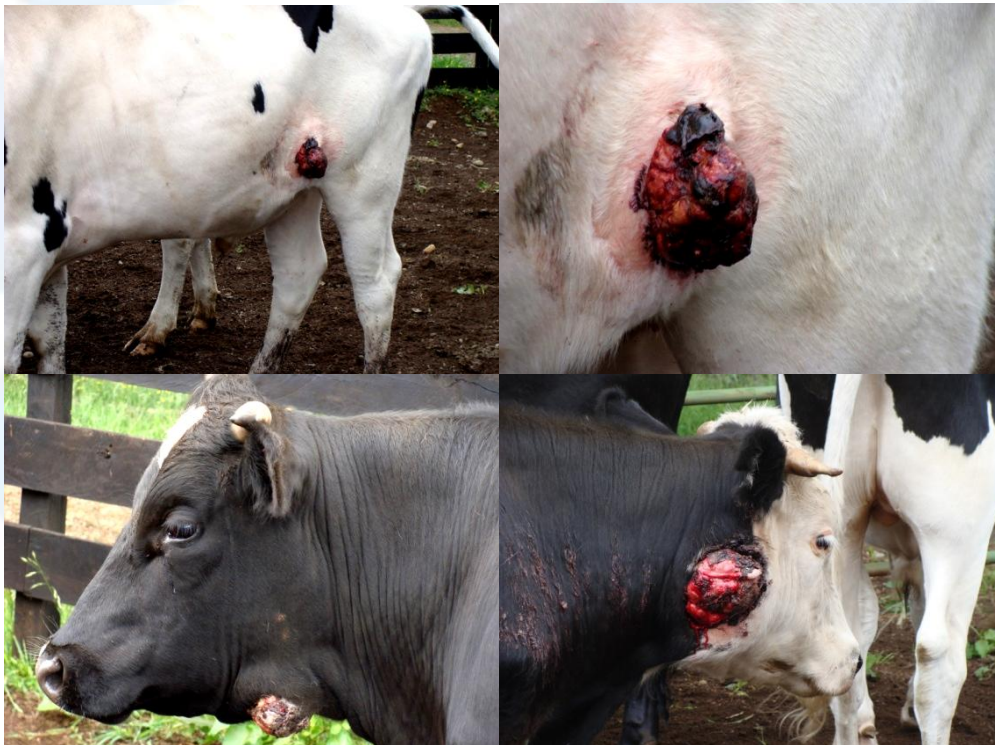

Please send your comments/questions to the whole LCPG list by hitting "reply to all".

A final document containing this material with answers and a brief discussion will be posted on the C. L. Davis website by the end of the current month ([http://www.cldavis.org/lcpg\\_english.html](http://www.cldavis.org/lcpg_english.html)).

G  
P  
D  
C  
L

