

Latin Comparative Pathology Group

The Latin Subdivision of the CL Davis Foundation

Diagnostic Exercise

Case #: 11 Month: July Year: 2011

Contributor: Santiago Diab, DVM, DACVP.

Clinical History: A blue-eyed white male American Paint foal showed signs of colic almost from birth. Euthanasia performed at one day of age.

Laboratory Findings: None

Necropsy Findings: See gross photos.

Gross and/or microscopic image:





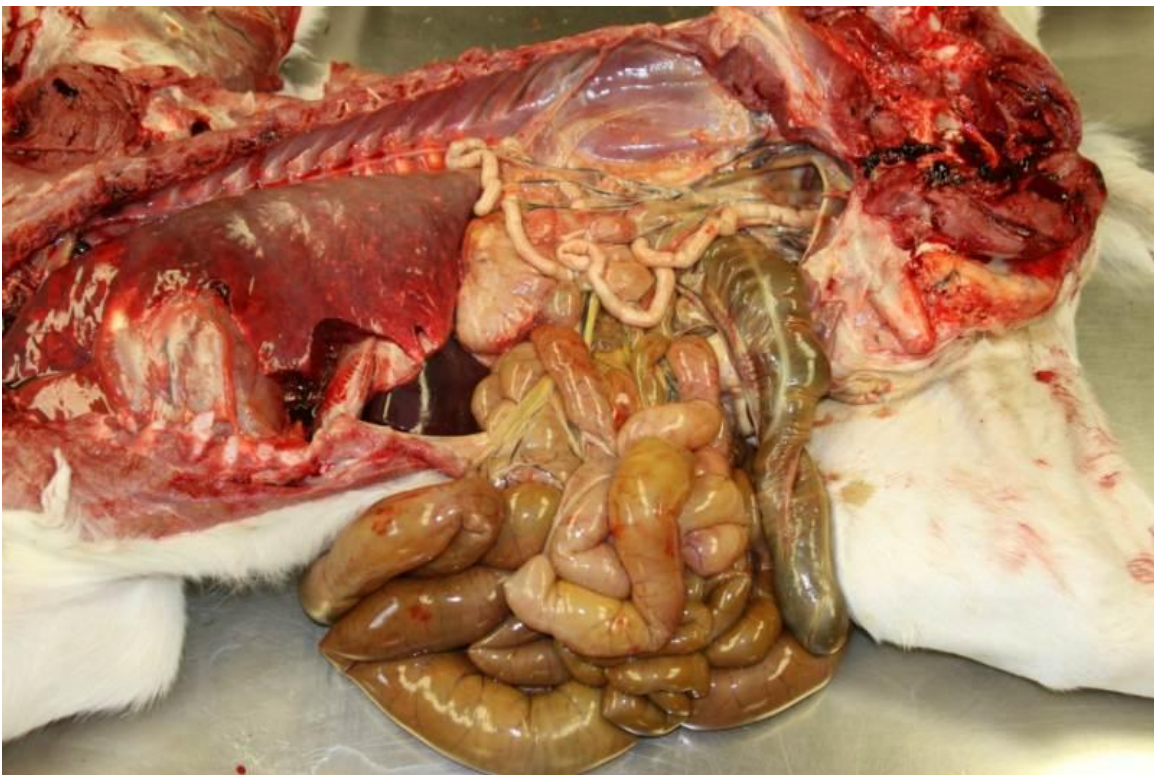

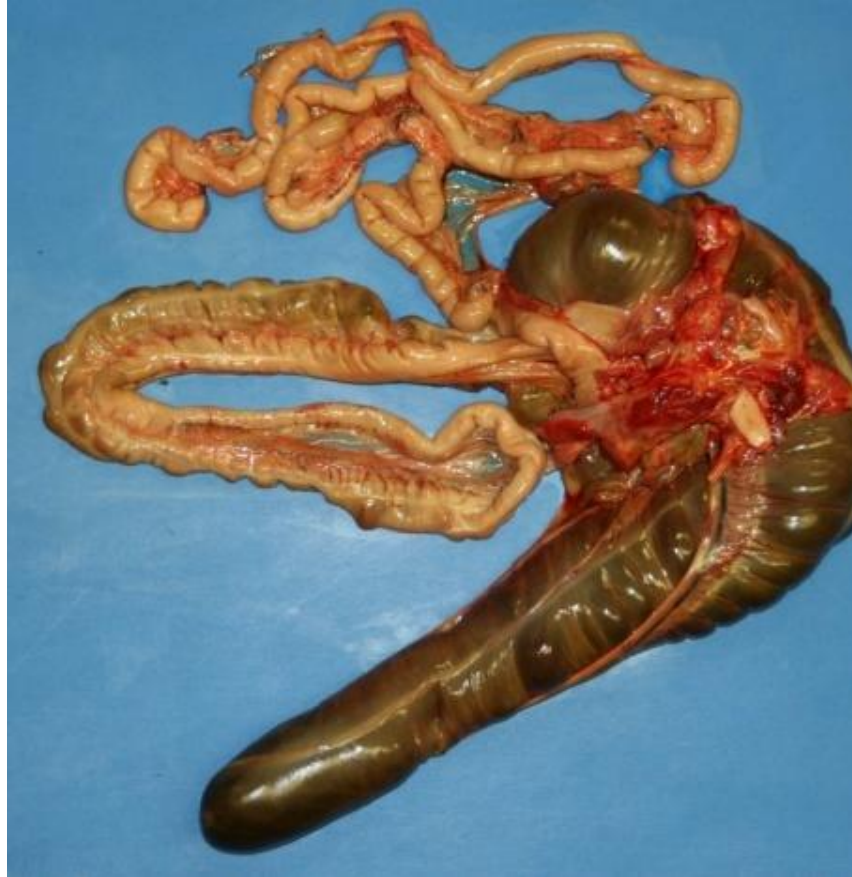

Follow-up questions:

1. Describe the gross abnormalities:
2. Histological findings:
3. Pathological diagnosis:
4. Name the condition:
5. Most commonly affected breed:
6. Cause:

Please send your comments/questions to the whole LCPG list by hitting "reply to all".

A final document containing this material with answers and a brief discussion will be posted on the C. L. Davis website by the end of the current month (http://www.cldavis.org/lcpg_english.html).